## A Case Report of a Massive Epignathus

Farhad Naleini<sup>1\*</sup>, Nazanin Farshchian<sup>1</sup>, Mahmood Mehrbakhsh<sup>1</sup>, Parisa Bahrami Kamangar<sup>2</sup>

1. Department of Radiology, Clinical Research Development Center, Kermanshah University of Medical Sciences, Kermanshah, Iran

2. Kermanshah University of Medical Sciences, Kermanshah, Iran

### \* Corresponding Author:

Farhad Naleini, Associate Professor Department of Radiology Kermanshah University of Medical Sciences, Kermanshah, Iran E-mail: dr.farhadnaleini@gmail.com

Received: December 28th, 2019 - Accepted: May 28th, 2020

#### **Abstract**

Epignathus is a rare congenital orofacial teratoma. Teratomas are tumors that originate from all three germs cell layers. Tumor size is an important prognostic factor, and we describe the case of massive epignathus identified by sonography at 25 weeks. Our case was a 35-year-old pregnant woman that was subjected to a routine ultrasound at 25 weeks of gestation, and epignathus was diagnosed. Labor pain started in the 28th week of the pregnancy, so the dead fetus was aborted, and curettage was conducted. A pathologic sample was sent to the laboratory, and benign teratoma was diagnosed. Because fetal epignathus has a wide range of outcomes, early prenatal diagnosis is essential for optimal management.

**Keywords:** Prenatal diagnosis, epignathus, teratoma.

## Introduction

Head and neck tumors are rare. Epignathus is a rare congenital orofacial teratoma of Rathke's pouch, and it usually appears as a mass that involves the sphenoid and the skull base [1-3]. Although several cases of epignathus were reported previously, its incidence is one per 35,000 to one per 200,000 births [4]. Epignathus has a wide range of outcomes; the tumor size and resultant respiratory distress of the newborn are the most important factors affecting the prognosis and the management plan [5, 3, 22].

Polyhydramnios due to impaired fetal swallowing, intrauterine death due to fetal hydrops and pre-eclampsia are all acute presentations [3]. In the living delivered fetus, immediate management of the airway subsequent to delivery is an emergent procedure that can prevent death in a neonate. Thus, the antenatal diagnosis is essential [1, 3]. In previously reported cases, some extraordinary characteristics were presented, but none of them were too massive and huge. However, we will present a case of massive epignathus.

# Case presentation

A female 35-year-old patient was referred to Imam Reza Hospital, Kermanshah, for the first time, to be evaluated by routine sonography. She did not have any previous sys-

temic disease. She had two curettages two and four years ago because of abortions in the second and third months of pregnancies. The patient complained of mild vaginal discharge but denied any amniotic fluid leakage. Based on the sonography, the fetus was female, and it was in cephalic presentation. The fetus was alive, and the patient was 25 weeks pregnant. When assessing the head and face, a mass was observed in the anterior part of the face. There were also some echogenic spots with posterior shadows in some parts of the tumor (Figures 1-2).

Although the tumor was massive and it concealed the face, the main source of the tumor was not evident; none-

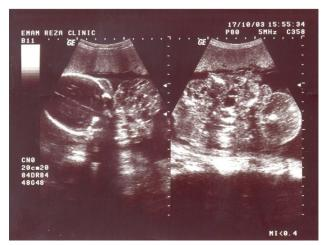

Figure 1: A heterogeneous, cystic-solid mass with calcified portions, anterior to the face.

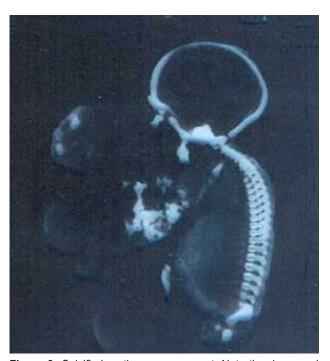

**Figure 2:** Calcified portions are apparent. Note the downward displaced mandible and extremely opened moth.

theless, the fetus' mouth was wide open and it was supposed that the tumor is originating from the hard palate. No other anomaly was found in other parts of the body. The level of amniotic liquid was normal. No other apparent anomaly was reported regarding the rest parts of the body. Labor pain started in the 28th week of the pregnancy and the dead fetus was aborted. A large,  $180 \times 130 \times 110$  mm lobulated mass was extruded from the extremely opened mouth of the fetus (Figure 3). A pathologic sample was sent to the laboratory and benign mature teratoma was diagnosed.

#### Discussion

Teratomas are rare tumors that may arise from different parts of the body. However, tumors arising at the level of the skull base are even rarer and are called epignathus [6]. Up to now, just less than 200 cases of this kind have been reported, and each one has had its specific characteristics and features. The sizes of reported teratomas are various; nevertheless, in our case, it was enormous. Tumor sizes found in other reports are presented in Table 1.

The largest tumor was reported by Yanez et al., and it was  $30 \text{ cm} \times 40 \text{ cm}$  [7].

Epignathus can originate from face bones, especially the palate, sphenoid, and ethmoid; in some cases, the tumor is too big and comes out of the mouth [1]. This mass could lead to disorders in swallowing and it might increase the amniotic fluid. Epignathus has a wide range of outcomes. The tumor size is an important factor affecting the prognosis and the management plan [3-5], and our case had a considerable size. The fetus was dead at 28 weeks. In the case of small tumors, the neonate could survive via surgery and controlling the airways.

Polyhydramnios was not observed in our case or Hassan's case [9]. The likely cause of this phenomenon may be the preterm premature rupture of membranes (PPROM) in our case. According to the medical history, the patient had vaginal discharge, but amniotic fluid leakage was not noted, although paraclinical tests were not performed. In other reported cases, there were some degrees of polyhydramnios due to impaired fetal swallowing [6, 10]. In our case, the tumor was a benign teratoma, and it was similar to those reported by other studies [6, 11]. This type of tumor is usually benign, and its malignant variant is rarely reported [8].

Early diagnosis of the disease is possible, and some authors have reported this type of tumor even by the 15th

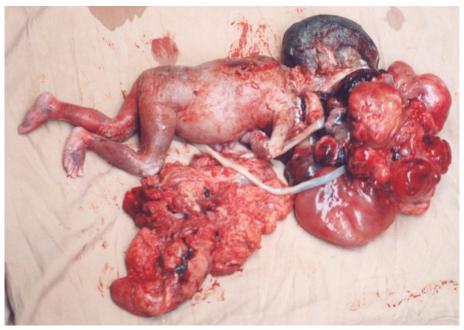

Figure 3: The aborted fetus.

Table 1: Epignathus characteristics reported in some case reports.

Author	Age of diagnosis	Sex		Size (mm)
Our case	25 weeks	Female	Massive epignathus	200×130
Sarioglu [6]	23 weeks	Male	Epignathus combined with two fetus-like structures resembling acardius	119×77×93
Clement [3]	17 weeks	Male	Early diagnosis	40×30×25
Gull [1]	15 weeks	Male	Early diagnosis	70 ×70
Hassan [9]	At birth	Male	Not diagnosed	100×70×50
Too [8]	28 weeks	Male	Malignant	80×100
Tsitouridis [10]	29 weeks	Female	Epignathus originating from the hard palate	100×120
Kotahari [14]	At birth	Female	Not diagnosed	80×100
Teixeira [15]	15 weeks	Female	Treated by surgery	35×20×20
Teixeira [15]	24 weeks	Male	Treated by surgery	25×17
Levine [16]	At birth	Male	Treated by surgery	179×80×50
Maeda [17]	At birth	Female	Treated by surgery	27×22×10
Shipp [18]	29 weeks		Intracranial extension	100×70×40
Johnston [19]	At birth	Male	Intracranial extension and treated by surgery	40×50
Yanez [7]	21 weeks	Female	Massive epignathus	400×300
Benson [20]	19 weeks	Female	Treated by surgery	25×25
Shah [21]	30 weeks	Female	Large teratoma	150×120×100
			=	

week of pregnancy [1]. Since the tumor presented was very large, it was possible to diagnose the disease quicker if the case would have been referred earlier; nevertheless, it would not have any impact on the disease prognosis. Fetal teratomas have different types of differentiation, varying from tumors containing mature tissue like bones to immature teratoma [6]. Accurate sonography is needed to evaluate the anatomy of the fetus. Sonographic findings are often represented by a cystic mass with heterogeneous echogenicity and frequently echogenic foci due to calcified components, in front of the face or within the mouth. In addition, maternal serum alpha-fetoprotein may increase. Also, because of swallowing disorders of the fetus, polyhydramnios may be observed [1, 12]. Intrauterine death due to hydrops and pre-eclampsia are other forms of acute presentation [3, 11].

Teratomas have varied etiologies. Chromosomal abnormalities are associated with cases of congenital teratomas, which commonly include trisomy 13, ring X-chromosome, mosaicism with inactive ring X-chromosome, gonosomal pentasomy 49, gene mutations, or abnormalities in the early embryonic development [22]. The tumor is composed of at least two germ cell layers [6]. Epignathus is more common among females [13], and the fetus was female in our case, too. The origin of this tumor is not yet recognized.

## Conclusion

Because the prognosis and management of epignathus depend on tumor size, early prenatal sonographic diagno-

sis is an important aspect in terms of follow-up and decision making.

## **Conflict of Interest**

The authors declare that there is no conflict of interest.

## References

- Gull I, Wolman I, Har-Toov J, Amster R, Schreiber L, Lessing JB, et al. Antenatal sonographic diagnosis of epignathus at 15 weeks of pregnancy. Ultrasound Obstet Gynecol 1999;13(4):271-3.
- 2. Lionel J, Valvoda M, Al-Abdul Hadi KA. "Giant Epignathus" A Case Report. Kuwait Medical J 2004;36(3):217-20.
- Clement K, Chamberlain P, Boyd P, Molyneux A. Prenatal diagnosis of an epignathus: a case report and review of the literature. Ultrasound Obstet Gynecol 2001;18(2):178-81.
- Holt GR, Holt JE, Weaver RG. Dermoids and teratomas of the head and neck. Ear Nose Throat J 1979;58(12):520-31.
- Zakaria MA. Epignathus (congenital teratoma of the hard palate): a case report. Br J Oral Maxillofac Surg 1986;24(4):272-6.
- Sarioglu N, Wegner RD, Gasiorek-Wiens A, Entezami M, Schmock J, Hagen A, et al. Epignathus: always a simple teratoma? Report of an exceptional case with two additional fetiforme bodies. Ultrasound Obstet Gynecol 2003;21(4):397-403.
- Yanez MG, Padilla FG, Morales MR, Pinto PT, Toinoco AV, Moreno FS. Teratoma nasofaringeo (epiganthus) en un recien nacido: A proposito deuncaso. http://www.ginecoguayas.com/articulos/medicos/Teratoma\_Nasofaringeo\_Epignathus.pdf.
- 8. Too S, Ahmad Sarji S, Yik Y, Ramanujam T. Malignant epignathus teratoma. Biomed Imaging Interv J 2008;4(2):e18.

- Hassan S, Sidek DS, Shah Jihan WD, Phutane G, Mutum SS. Massive lingual teratoma in a neonate. Singapore Med J 2007;48(8):212-14.
- Tsitouridis I, Sidiropoulos D, Michaelides M. Sonographic evaluation of epignathus. Hippokratia 2009;13(1):55-7.
- Ekici E, Soysal M, Kara S, Dogan M, Gokmen O. Prenatal diagnosis of epignathus causing acute polyhydramnios. Acta Obstet Gynecol Scand 1996;75(5):498-501.
- Smart PJ, Schwarz C, Kelsey A. Ultrasonographic and biochemical abnormalities associated with the prenatal diagnosis of epignathus. Prenat Diagn 1990;10(5):327-32.
- Calderon S, Kaplan I, Gornish M. Epignathus. Case report of long-term survival with no surgery. Int J Oral Maxillofac Surg 1991;20(6):322-4.
- Kotahari PR, A. J, Kulkarni B. Congenital Naso-Pharyngeal Teratoma with Cleft Palate. J INDIAN ASSOC PEDIATR SURG 2004;9:42-45.
- Teixeira FSA, Teixeira Junior FAA, Aguiar LCB, Barbosa MAC, Sampaio VMR, Freitas RS. Epignatus: relato de dois casos. Rev Bras Cir Craniomaxilofac 2010;13(1):63-68.
- Levine AB, Alvarez M, Wedgwood J, Berkowitz RL, Holzman I. Contemporary management of a potentially lethal fetal anomaly:

- a successful perinatal approach to epignathus. Obstet Gynecol 1990;76(5 Pt 2):962-6.
- Maeda K, Yamamoto T, Yoshimura H, Itoh H. Epignathus: a report of two neonatal cases. J Pediatr Surg 1989;24(4):395-7.
- Shipp TD, Bromley B, Benacerraf B. The ultrasonographic appearance and outcome for fetuses with masses distorting the fetal face. J Ultrasound Med 1995;14(9):673-8.
- Johnston JM, Vyas NA, Kane AA, Molter DW, Smyth MD. Giant intracranial teratoma with epignathus in a neonate. Case report and review of the literature. J Neurosurg 2007;106(3 Suppl):232-6.
- Benson RE, Fabbroni G, Russell JL. A large teratoma of the hard palate: a case report. Br J Oral Maxillofac Surg 2009;47(1):46-9.
- Shah FA, Raghuram K, Suriyakumar G, Dave AN, Patel VB. Congenital teratoma of nasopharynx. Ind J Radiol Imag 2002;12(2):201-02.
- Mahesh Kumar K, Veligandla I, Lakshimi ARV, Pandey V. Congenital Giant Teratoma Arising from the Hard Palate: A Rare Clinical Presentation. Journal of Clinical and Diagnostic Research. 2016 Jul, Vol-10(7).